

**Title:**

**Foreign body impaction between diverticula: an uncommon cause of chronic abdominal pain**

**Authors:**

Luís Santos, Marta Gravito-Soares, Elisa Gravito-Soares, Pedro Figueiredo

DOI: 10.17235/reed.2023.9485/2023

Link: [PubMed \(Epub ahead of print\)](#)

Please cite this article as:

Santos Luís, Gravito-Soares Marta, Gravito-Soares Elisa , Figueiredo Pedro. Foreign body impaction between diverticula: an uncommon cause of chronic abdominal pain. Rev Esp Enferm Dig 2023. doi: 10.17235/reed.2023.9485/2023.

*This is a PDF file of an unedited manuscript that has been accepted for publication. As a service to our customers we are providing this early version of the manuscript. The manuscript will undergo copyediting, typesetting, and review of the resulting proof before it is published in its final form. Please note that during the production process errors may be discovered which could affect the content, and all legal disclaimers that apply to the journal pertain.*

CC 9485

## Foreign body impaction between diverticula: an uncommon cause of chronic abdominal pain

Luís Santos<sup>1</sup>, Marta Gravito-Soares<sup>1,2</sup>, Elisa Gravito-Soares<sup>1,2</sup>, Pedro Figueiredo<sup>1,2</sup>

<sup>1</sup>Gastroenterology Department. Centro Hospitalar e Universitário de Coimbra. Coimbra, Portugal. <sup>2</sup>Faculty of Medicine. University of Coimbra. Coimbra, Portugal

**Correspondence:** Luís Santos

e-mail: luispedroasantos@gmail.com

*Conflict of interest: the authors declare no conflict of interest.*

**Keywords:** Foreign body. Colon. Diverticular disease.

*Dear Editor,*

A female in her 70s with a medical history of hypertension and dyslipidemia was admitted for a colonoscopy due to long-term abdominal pain. During the procedure, a sharp cylindrical foreign body was identified in the sigmoid colon, imprisoned in two diametrically opposite diverticular orifices, with purulent drainage and exuberant reactive inflammatory tissue in each diverticulum (Fig. 1A). Careful mobilization from both diverticular orifices into the colon lumen and safe removal were performed using rat tooth forceps, without interurrences (Fig. 1B and C). The removed foreign body was a chicken bone about 3 cm in size (Fig. 1D). The plain abdominal X-ray showed no evidence of pneumoperitoneum. Empirical antibiotic therapy was started with complete resolution of abdominal pain during follow-up.

### Discussion

Most foreign bodies lodged in the colon are treated conservatively as they typically pass without intervention. However, they can cause damage to the colonic mucosa

and lead to perforation or infections (namely peritonitis, peritoneal abscesses, and fistulas) (1). International guidelines are unclear regarding the endoscopic management of lower gastrointestinal foreign bodies (2). The endoscopic approach has proved to be an effective strategy for the removal of colonic foreign bodies, even in the presence of complex diverticular disease (1,3).

This case report represents a successful endoscopic retrieval of a long-term symptomatic colonic foreign body that prevented additional damage and eventual complications, avoiding surgery with significant morbidity and mortality.

## References

1. Ross E, McKenna P, Anderson JH. Foreign bodies in sigmoid colon diverticulosis. *Clin J Gastroenterol* 2017;10(6):491-7. DOI: 10.1007/s12328-017-0786-4
2. Ikenberry SO, Jue TL, Anderson MA, et al. Management of ingested foreign bodies and food impactions. *Gastrointest Endosc* 2011;73(6):1085-91. DOI: 10.1016/j.gie.2010.11.010
3. Komninos ID, Tsiligianni IG. Foreign body ingestion mimicking irritable bowel syndrome: a case report. *J Med Case Rep* 2010;4:244. DOI: 10.1186/1752-1947-4-244

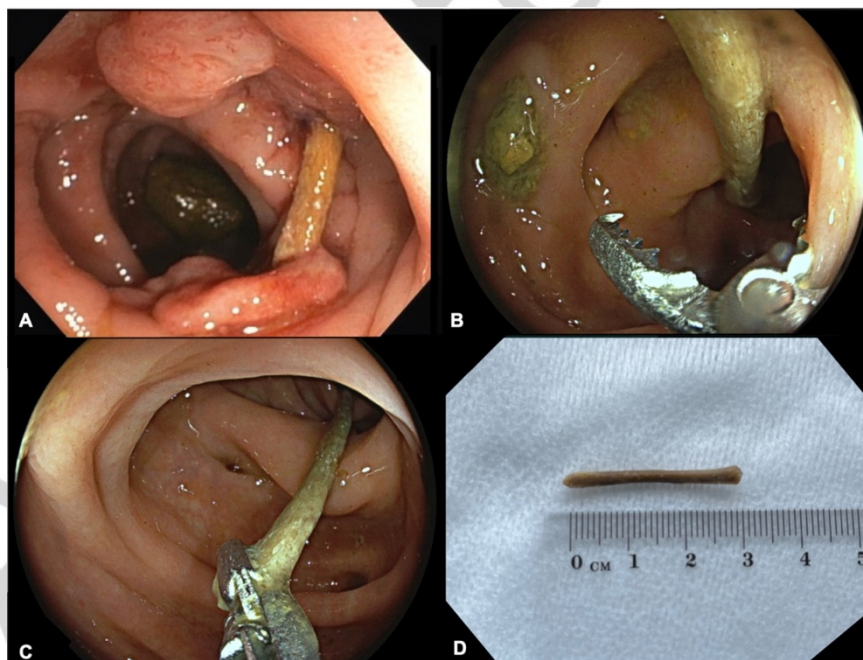

Fig. 1. A. Foreign body imprisoned in the sigmoid colon. B and C. Mobilization and removal of the foreign body using rat tooth forceps. D. The removed foreign body was a chicken bone about 3 cm in size.

Accepted Article